



## RESEARCH ARTICLE

### Recovery of Chickens Affected with Tibial Dyschondroplasia by Application of Grape Seed Extract through Downregulating CA2 Gene and Enhancing Liver Functions

Hammad Qamar<sup>1,2</sup>, Khalid Mehmood<sup>1,3</sup>, Aoyun Li<sup>1</sup>, Muhammad Waqas<sup>1,4</sup>, Mudassar Iqbal<sup>1,3</sup>, Lihong Zhang<sup>1</sup>, Xiaole Tong<sup>1</sup> and Jiakui Li<sup>1,2,\*</sup>

<sup>1</sup>College of Veterinary Medicine, Huazhong Agricultural University, Wuhan 430070, PR China; <sup>2</sup>College of Animals Husbandry and Veterinary Medicine, Tibet Agricultural and Animal Husbandry University, Linzhi, Tibet 860000, PR China; <sup>3</sup>University College of Veterinary & Animal Sciences, Islamia University of Bahawalpur-63100, Punjab, Pakistan; <sup>4</sup>Faculty of Veterinary & Animal Sciences, University of the Poonch, Rawalakot, District Poonch 12350, Azad Jammu & Kashmir, Pakistan

\*Corresponding author: [lijk210@sina.com](mailto:lijk210@sina.com)

#### ARTICLE HISTORY(19-007)

Received: January 08, 2019  
Revised: May 10, 2019  
Accepted: May 21, 2019  
Published online: May 25, 2019

#### Key words:

Broiler  
Carbonic anhydrase  
Liver oxidative stress  
Tibial dyschondroplasia  
lesion  
Toxicity

#### ABSTRACT

Globally Tibial Dyschondroplasia (TD) is a serious metabolic syndrome in broilers that is identified by the accretion of the growth plate (GP) into the tibialmetaphyseal portion. Grape seed extract (GSE) is a well-known significant antioxidant since it possesses multifaceted anti-inflammatory, anti-cancer and reducing reactive oxygen ability. The experiment was intended to evaluate the proficiency of GSE to recover the chicks affected with TD. For this purpose, 210 chicks were bought and fed normal starter feed for the first 3 days. After that two groups were made having 70 (Control group; normal feed) and 140 chickens (Thiram group; normal feed+ thiram @ 50 mg/kg). Further two equal divisions were made in Thiram group on 7<sup>th</sup> day viz TD group and GSE group (@ 50 mg/kg/day). GSE significantly ( $P<0.05$ ) reverted the blood serum profile and liver antioxidants metabolites and, reduced the histopathological abrasion of the liver as compared to the TD group. Furthermore, GSE chicks exhibited a significant decrease ( $P<0.05$ ) in CA2 gene expression and less mortality, TD score and GP size. In inference, GSE is a natural plant-based extract which owns solid scavenging and bone healing property, and strong antioxidant capacity. GSE provided recovery to chicks affected with TD chicks via dropping TD score, whereas stabilized the GP width through the CA2 mRNA downregulation.

©2018 PVJ. All rights reserved

**To Cite This Article:** Qamar H, Mehmood K, Li A, Waqas M, Iqbal M, Zhang L, Tong X and Li J, 2019. Recovery of chickens affected with tibial dyschondroplasia by application of grape seed extract through downregulating ca2 gene and enhancing liver functions. Pak Vet J. <http://dx.doi.org/10.29261/pakvetj/2019.076>

#### INTRODUCTION

Broiler chickens are challenged with various leg problems however, Tibial Dyschondroplasia (TD) is a serious metabolic disease affecting broiler production globally. In this disease, white cartilage is accumulated in the tibial metaphyseal portion, which causes the non-mineralization and avascularization in the tibial growth plate (GP) of the chicken (Tian *et al.*, 2013; Mehmood *et al.*, 2018a). Normally, chondrocytes in the GP have a key role in cartilage vascularization, minerals deposition and bone formation but in TD there is abnormal development of chondrocytes (Shahzad *et al.*, 2015).

Numerous reasons involved in the induction of TD in chickens e.g. daily management, commercial variety, feed

nutrient content, genetic growth rate and food toxins (Rekaya *et al.*, 2013). Leg infections, bone fractures and lameness are the secondary infections that are also noticed in TD and it leads to severe financial loss and disturbs animal health and welfare. The onset of TD disease mainly involved the pattern of osteoblasts and osteoclasts differentiation and their growth (Ruff *et al.*, 2013). Thiram has been regarded as a susceptible element to bring TD in broilers (Zhang *et al.*, 2019) and the signs are analogous to the chickens affected with TD in a natural way (Rath *et al.*, 2007). Recently scientists confirmed the effectiveness of Thiram as a strong TD inducing agent along with the reduction in production parameters and liver index (Iqbal *et al.*, 2016), and reduction in angiogenesis in tibia GP and destruction of the normal

columns of chondrocytes (Zhang *et al.*, 2018), however the ultimate pathway involved in TD induction in chickens remains unclear.

Proanthocyanidins are the natural compounds found in plant-based foods (like grape seeds). Grape seed proanthocyanidin extract (GSE) is extracted from grape seeds which contained favorable amounts of polymerized oligomers, polyphenolic flavonoids and oligomeric proanthocyanidins. Chinese used traditional medicines and GSE for the betterment of their fitness and animal health (Zhen *et al.*, 2014). GSE played an important role in promoting anti-mutagenic (Sharma and Katiyar 2010), myocardial protecting (Demirkaya *et al.*, 2009) and neurons protecting (Ahn *et al.*, 2011) ability in various experimental trials. It is a well-known significant antioxidant since it possesses versatile anti-inflammatory, anti-cancer and absorbing reactive oxygen ability (Sayin *et al.*, 2014). As compared to vitamin A, C and E GSE showed significantly increased protection against DNA damage, free radicals and lipid peroxidation (Xu *et al.*, 2015). Moreover, GSE improved the immunity, body weight gain and spleen oxidative status in mice (Long *et al.*, 2016). It could also help in the prevention of liver and kidney damage induced by the toxic effects of drugs (Engelbrecht *et al.*, 2007). Broilers challenged with aflatoxicosis showed significantly increased activities of serum antioxidants and decreased contents of malondialdehyde (MDA) after the administration of GSE (Rajput *et al.*, 2018). However, until now no one has reported the beneficial effects of GSE against TD.

So, this experimental trial was carried out to evaluate the effects of GSE on production parameters, TD score, serum profile and liver functions in TD affected broilers.

## MATERIALS AND METHODS

**Ethical approval:** At Huazhong Agricultural University, Wuhan, China, the Ethics Committee of Research and Animal Welfare Department are responsible for approval of ethics and experimental design. So, Approval was taken from this committee (approval code no. 31273519).

**Experimental design:** Day old chicks (Arbor Acres, n=210), having 47±5g weight, were bought from a commercial hatchery at Chengdu and reared for 18 days. The standardized environment with proper ventilation i.e. 60% humidity level and 93 °F temperature was provided. For the first 3 days, all the chicks had free access to fresh water and starter feed. After that two groups were made having 70 and 140 chickens in Control and Thiram group respectively. Control group received the normal diet whereas thiram (@ 50 mg/kg/day) was given in the Thiram group to induce TD (Iqbal *et al.*, 2016; Mehmood *et al.*, 2018a, 2018b). Further two equal divisions (n=70 each) were made in Thiram group on 7<sup>th</sup> day viz TD group and GSE group. TD group received the normal diet without the addition of thiram whereas grape seed extract was given @ 50 mg/kg daily via the intraperitoneal route to GSE group from day 7 till the end of the experiment (Wen *et al.*, 2008; Long *et al.*, 2016).

**Analysis of production performance:** Production performance i.e. body weight, feed consumption, FCR

(feed conversion ratio) along with the no. of dead birds and lame birds were noticed. The cervical dislocation was done to slaughter the fifteen (n=15 from each treatment) randomly selected chicks on day 7, 10, 14 and 18. After slaughtering the GP width of the tibia was recorded and few bones were saved at -80 °C for the polymerase chain reaction (RT-qPCR) analysis in the future.

**Analysis of serum biochemicals:** Collection of blood was done from all treatments (n=15 each) on day 7, 10, 14 and 18 by cardiac puncture. Centrifugation (3000×g for 20min) was done to obtain the blood serum from blood samples and stored at -20 °C till the analyses of AST, ALT and ALP concentrations (stated in U/L; unit per litre).

**Analysis of liver antioxidants and hematoxylin & Eosin (H&E) staining:** On day 7, 10, 14 and 18 liver samples were collected from all treatments and were kept under freezing temperature (-70°C) for future use for the analyses of T-AOC, GSH-Px and SOD (shown in U/mg; Unit per milligram of protein) contents, and MDA proportion (shown in nmoles/g; nanomoles/gram). For histopathological inspection, liver tissues were fixed by using neutral buffered formalin (10%), then rooted and cleansed with paraffin and xylene correspondingly, small parts of 5 µm were cut down and H&E staining was done (Rajput *et al.*, 2018).

**Extraction of RNA and RT-qPCR analysis:** Tibial GP (n=10) from all groups were used to extract the RNA by Trizol chemical (Invitrogen, United States). Then cDNA was translated from RNA by a commercially available kit. Following primers were made and used during the RT-qPCR. For CA2 R: 5'-CATTTCATGCAGTGGTGGAGT AGTCA-3' F: 5'-CCATTCAAACCAAGGGGAAAC AT-3' and for GAPDH R: 5'-TGGAAGATGGTGTATGGCCTTT CCATTG-5' F: 5'-CCTTCATTGACCTTCACTACATG GTCTA-3' primers were used. GAPDH was regarded as a housekeeping gene. All the samples were run in quadruple by means of Applied Biosystems PCR machine.

**Statistical analysis:** All Data was analyzed using two-way ANOVA design in SPSS 19.0 software. Significant results between two means were sorted out using student t-test. Whole data are shown as mean values ±SD (standard deviation) and a significant difference was declared if values having P<0.05.

## RESULTS

**Growth performance and mortality:** The feed consumption (Fig. 1B) and body weight (Fig. 1A) were improved after the administration of GSE but when compared with the TD and Control group, there was no significant difference. Feed conversion ratio (FCR) was decreased significantly (P<0.05) in the GSE group when compared with the TD group on the 18<sup>th</sup> day (Fig 1C). Overall death ratio (Fig. 1D) was increased significantly (P<0.05) in broilers affected with TD in comparison with other groups. However, GSE administration reduced the stress in birds and mortality frequency was decreased significantly (P<0.05) when compared with TD chicks.



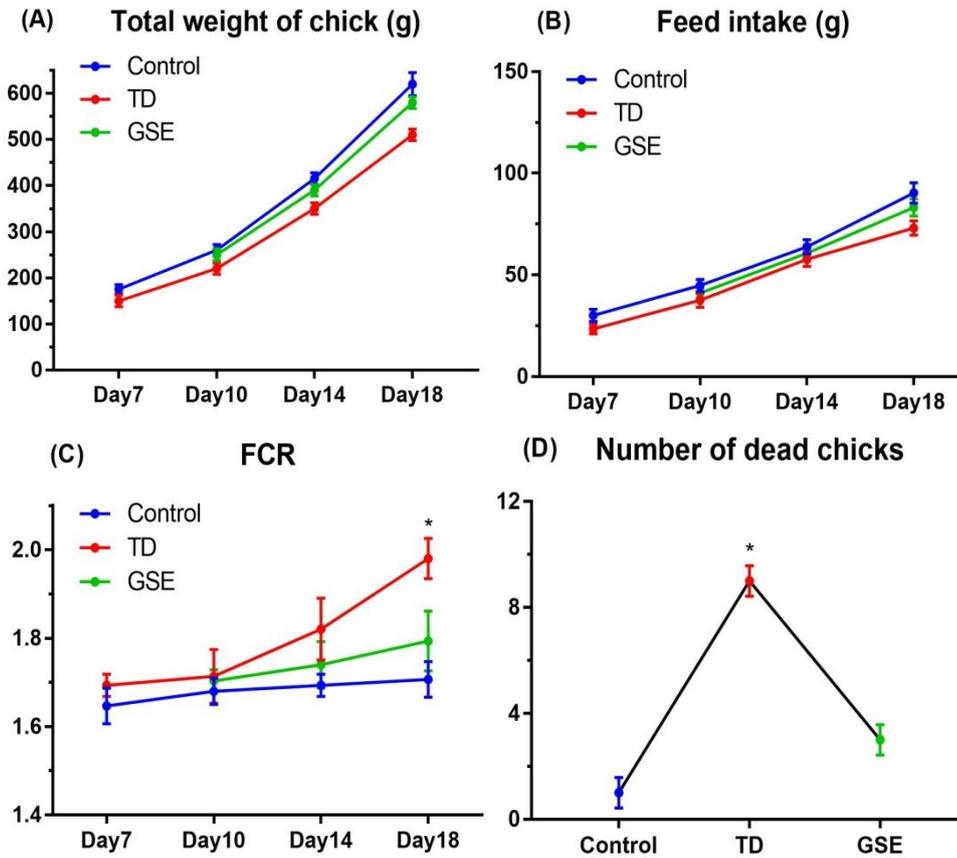

**Fig. 1:** Production performance evaluation. Mean chicks weight (A); Feed consumption (B); Feed conversion efficacy (C); Mortality of chicks between all treatments (D). GSE supplementation improved the body weight, FCR, feed consumption and survival rate as compared to the TD chicks. The mean results  $\pm$ SD are shown in graphs. \* $P < 0.05$ .

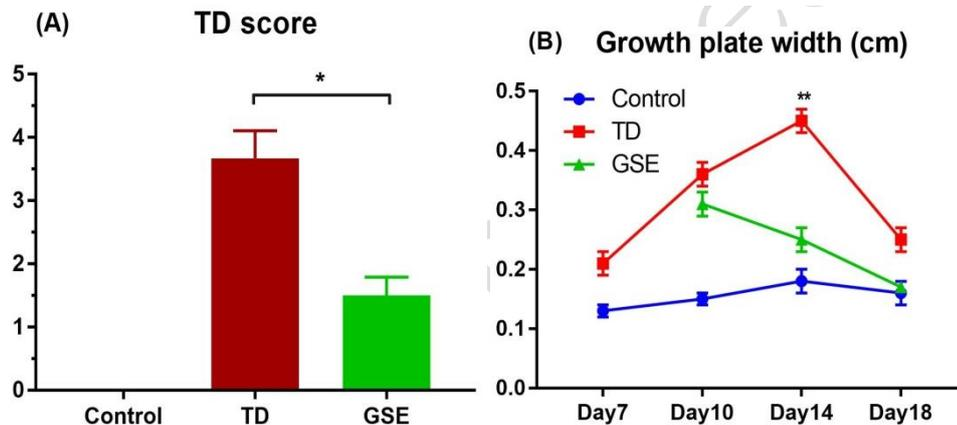

**Fig. 2:** Mean TD score between three treatments (A); Growth plate width of the proximal tibia on various days (B). GSE chicks exhibited a significant decrease in score of TD and GP measurement. \*\* $P < 0.01$ ; \* $P < 0.05$ .

**Effect of GSE on TD score, growth-plate width, and lameness:** The TD score (Fig. 2A) and GP width (Fig. 2B) was increased significantly ( $P < 0.01$ ) in chicks exposed to thiram when compared with healthy chickens through GSE supplementation significantly decreased ( $P < 0.01$ ) the TD score and GP width. Throughout the experiment, chicks were physically inspected and TD chicks (Fig. 3B) showed signs of stressful body state, lameness and improper gait whereas, healthy birds were active and walk normally (Fig. 3A). After GSE supplementation, the chickens' normal gait and the standing position were restored (Fig. 3C). Distended GP was observed in proximal tibia of TD chicks (Fig. 3G), but GSE supplementation leads to the development of a normal growth plate (Fig. 3H).

**Analysis of blood serum profile and liver histopathological inspection:** The AST (Fig. 4A) and

ALT (Fig. 4B) concentrations were increased significantly ( $P < 0.05$ ) accompanied by the reduction in the ALP level (Fig. 4C) in thiram treated chickens as compared to the healthy chickens. The high levels of serum biochemicals indicate liver destruction and abnormal liver metabolism. From liver H&E staining results, karyopyknosis and irregular arrangement of hepatocytes were observed in TD affected birds whereas Control group possessed the normal hepatocytes with a tight arrangement. After GSE supplementation, liver histopathological lesions disappeared and, irregular cells lining and haemorrhages were decreased (Fig. 5). After GSE supplementation, a remarkable decrease ( $P < 0.05$ ) in ALT and AST contents while the increase in ALP level significantly ( $P < 0.05$ ) were noticed in comparison with TD chicks but non-significant results were attained after comparing with healthy chickens on day 18.



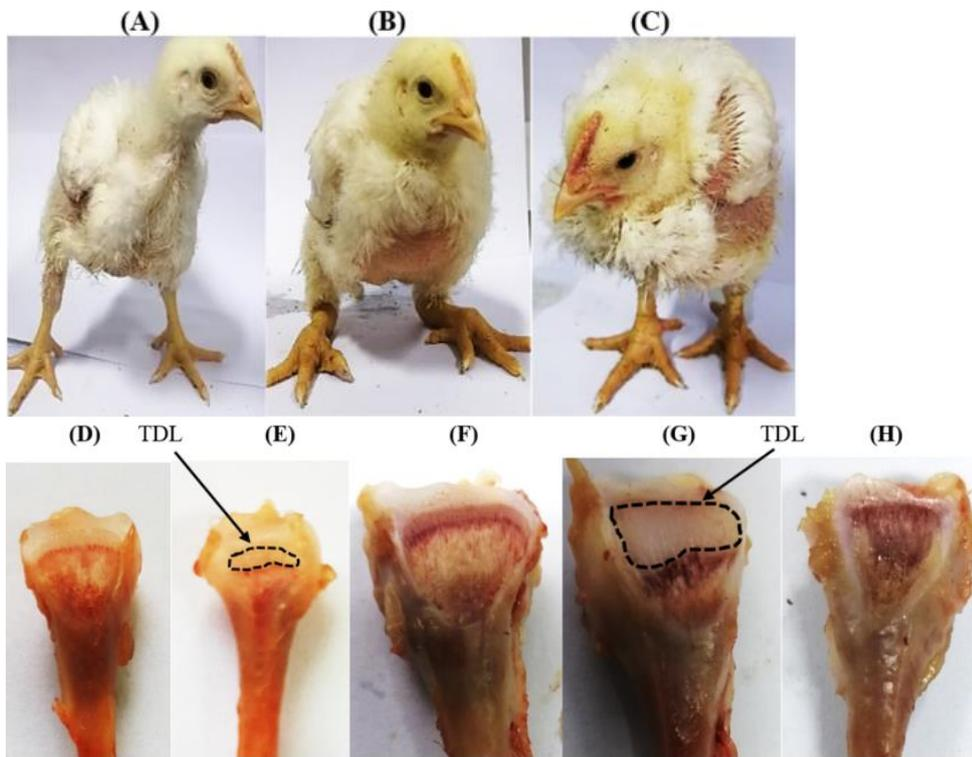

**Fig. 3:** Physical inspection of chickens. On day 18 Control (Chick looks active) (A), TD (Lameness can be observed) (B) and GSE group (Normal gait restored) (C). On day 7 tibia growth plate of Control (Normal GP) (D) and TD group (Chick had TD Lesion) (E). On day 18 growth plate of Control (Normal GP) (F), TD (Chick had TD Lesion) (G) and GSE group (Extended GP width) (H). Extended GP width and improper gait were observed in the TD group.



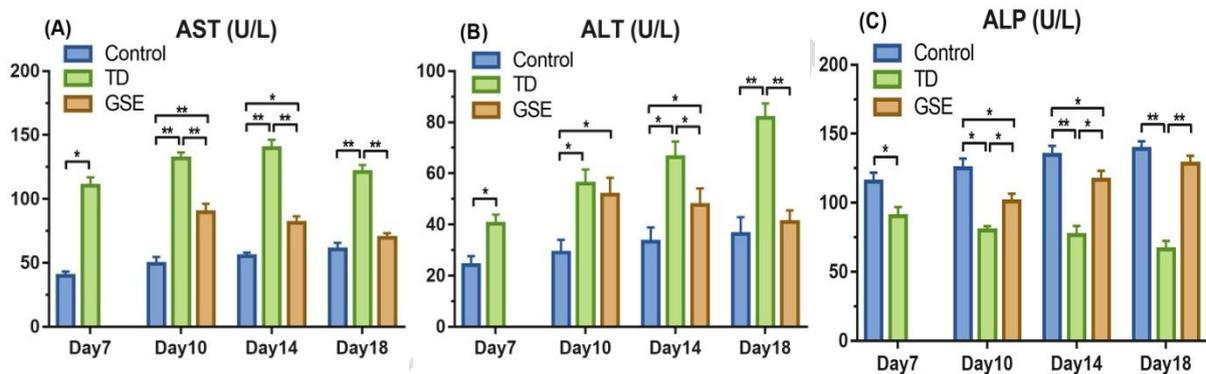

**Fig. 4:** Blood serum profile analysis. Aspartate aminotransferase (AST) (A), Alkaline phosphatase (ALP) (B) and Alkaline phosphatase (ALP) analysis (C). The mean results  $\pm$  SD are shown in graphs. TD chicks exhibited increased contents of AST and ALT and decreased amount of ALP in comparison with other chicks. \* $P < 0.05$ ; \*\* $P < 0.01$ .



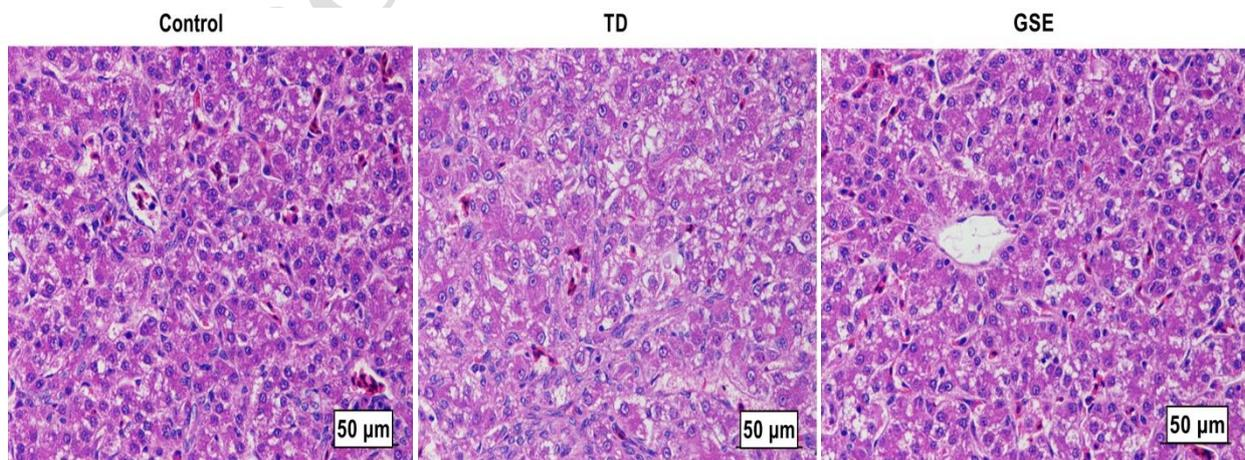

**Fig. 5:** H&E staining. From liver H&E staining results, karyopyknosis and irregular arrangement of hepatocytes were observed in TD affected birds whereas Control group possessed the normal hepatocytes with a tight arrangement. After GSE supplementation, liver histopathological lesion disappeared and, irregular cells lining and haemorrhages were decreased.



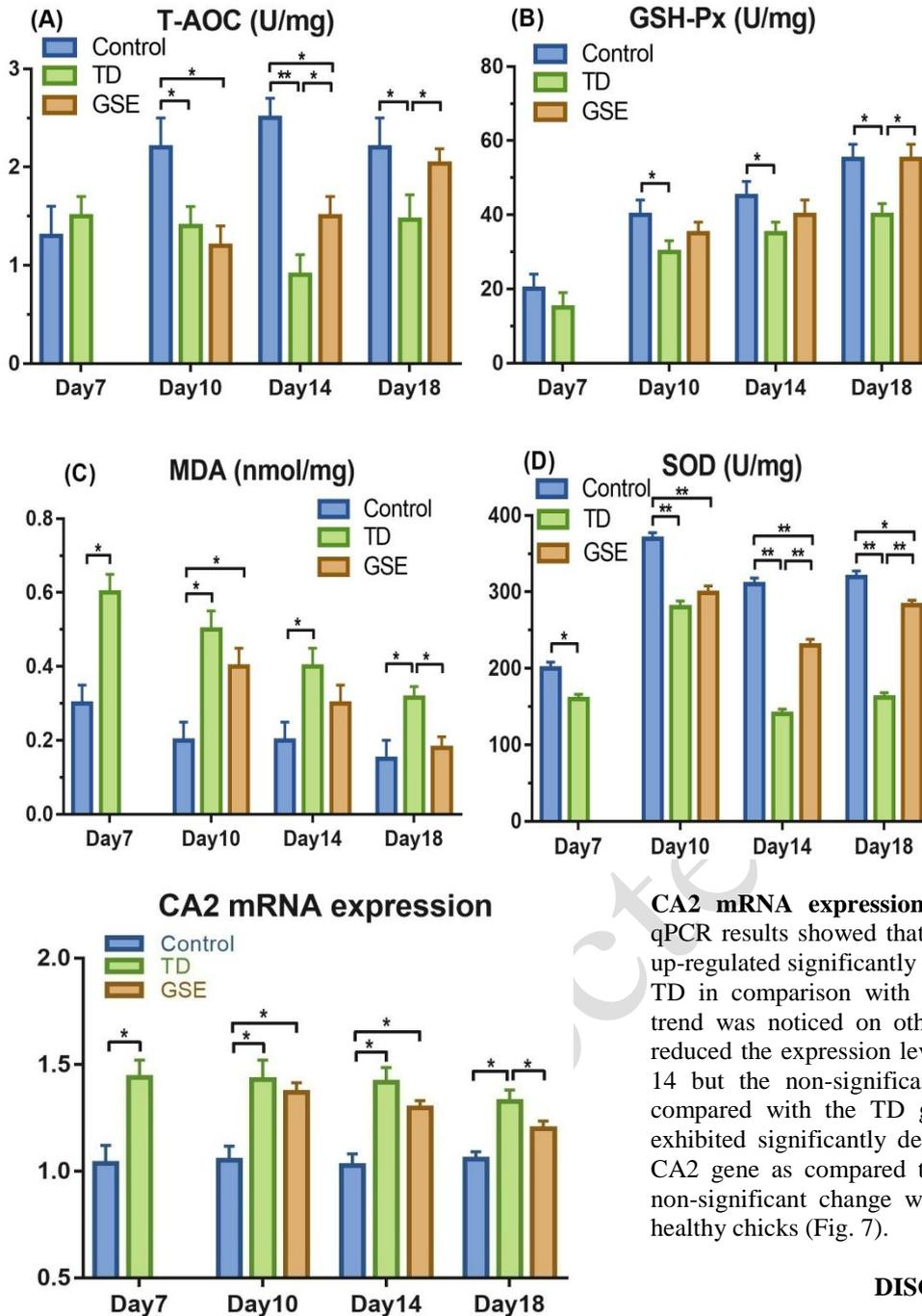

**Fig. 6:** Evaluation of liver antioxidant status. Measurement of T-AOC (A), GSH-Px (B), MDA (C) and SOD (D) were done using a spectrophotometer. The mean results  $\pm$  SD are shown in graphs. Thiram provision raised the MDA amount and lessened the GSH-Px, SOD and T-AOC contents while GSE supplementation reverted the disturbed levels of enzymes and improved the bird's antioxidant status. \* $P < 0.05$ ; \*\* $P < 0.01$ .

**Fig. 7:** Variation in CA2 gene expression. The mean results  $\pm$  SD are shown in the graph. TD chicks exhibited higher expression of CA2 gene as compared to healthy chicks but GSE supplementation suppressed the mRNA expression of CA2 gene. \* $P < 0.05$ .

**Evaluation of liver antioxidant status:** The liver antioxidant enzymes were measured to evaluate the GSE effect on oxidative stress and hepatic toxicity and results revealed that MDA percentage (Fig. 6C) was increased significantly ( $P < 0.05$ ) while decrease in GSH-Px (Fig. 6B), SOD (Fig. 6D) and T-AOC (Fig. 6A) amount significantly ( $P < 0.05$ ) were observed in TD affected birds as compared to healthy chicks. However, supplementation of GSE significantly revert ( $P < 0.05$ ) the disturbed levels of liver antioxidant enzymes when compared with the TD group but non-significant results were obtained when compared with healthy chickens.

**CA2 mRNA expression in tibia growth plate:** RT-qPCR results showed that on day 7 CA2 expression was up-regulated significantly ( $P < 0.05$ ) in chicks affected with TD in comparison with healthy chicks. The analogous trend was noticed on other days. GSE supplementation reduced the expression level of CA2 gene on day 10 and 14 but the non-significant change was detected when compared with the TD group. On day 18 GSE group exhibited significantly decreased ( $P < 0.05$ ) expression of CA2 gene as compared to the TD group, however, the non-significant change was noticed in comparison with healthy chicks (Fig. 7).

## DISCUSSION

Globally, Tibial dyschondroplasia is a serious bone-related metabolic disorder in commercial broilers, which affects the metaphyseal part of the tibia and leads to the accretion of growth plate cartilage. Tibial dyschondroplasia like sudden death and ascites is one of the nutritional and metabolic syndromes which negatively affect the fast-growing broilers' production performance (Li *et al.*, 2015). Poultry meat industry all over the world is challenged with a heavy financial loss because of TD prevalence (Li *et al.*, 2008).

The normal structure of tibia growth plate in healthy chicks looks like an arc circular shape having a small, smooth and definite edge with equivalent width (Tian *et al.*, 2013). However, in case of abnormal GP in TD chickens, avascularization, cell anomalous growth, non-mineralization and formation of a white milky plug can be observed (Shahzad *et al.*, 2014b), which leads to abnormal

gait and complications in standing (Nabi *et al.*, 2016). Recently scientists revealed that GP measurement was enlarged and TD score was higher in chicks treated with thiram because of which birds had more infection and difficulties in walking and standing (Mehmood *et al.*, 2018a). Grape seed extract supplementation reduced the TD lesion in growth plate cartilage significantly and decreased the TD score and proper gait and normal standing ability was restored. These outcomes were also reported by former scholars (Iqbal *et al.*, 2018; Mehmood *et al.*, 2019b).

Thiram is used in experimental birds for the induction of TD to explore the fundamental pathway of TD. However, liver metabolic activities are disturbed by the poisonous effects of thiram (Shahzad *et al.*, 2014b; Mehmood *et al.*, 2019a). Chicken tibial cartilage is developed by a series of processes and there is involvement of various key enzymes which plays a pivotal role in cartilage development. These enzymes are believed to have an important task in liver metabolism. Thiram negatively affects liver enzymes production like altering GSH and SOD concentration that can cause oxidative stress and halt liver functions. The MDA product is finally released as the consequences of disturbance in the lipid peroxidation of the plasma membrane caused by the oxidative stress (Perry *et al.*, 2010; Shahzad *et al.*, 2014b). Liver damages were observed after treating rats with thiram and AST contents were significantly higher as reported by a former scientist. Altering amounts of ALT and AST are regarded as imperative biomarkers of liver bad health. The ability of initial chondrocytes to differentiate into mature bone cells and the minerals precisely linked with cartilage restructuring can be attributed to the ALP activity (Phull *et al.*, 2016). Our study revealed that AST contents were significantly increased after the provision of thiram to chickens. The high levels of serum biochemicals indicate liver destruction and abnormal liver metabolism. From liver H&E staining results, karyopyknosis and irregular arrangement of hepatocytes were observed in TD affected birds whereas Control group possessed the normal hepatocytes with a tight arrangement. After GSE supplementation, liver histopathological lesion disappeared and, irregular cells lining and hemorrhages were decreased. The liver antioxidant enzymes were measured to evaluate the GSE effect on oxidative stress and hepatic toxicity and results revealed that significant decrease in MDA percentage, while a significant increase in GSH-P, SOD and T-AOC amount were observed in TD affected birds as compared to healthy chicks. However, supplementation of GSE significantly revert the disturbed levels of liver antioxidant enzymes. Grape seed extract supplementation eases the oxidative stress and reduced the liver damages. Almost all the inflammatory disorders have similar underlying pathological mechanism because of which toxicity and the oxidative stress is increased (Li *et al.*, 2015). Numerous factors are involved in the onset of the liver oxidative stress, however, the main detoxification and metabolism of the body are done by the liver so any disturbance in the liver directly affects the production parameters of the chicken. Supplementation of the antioxidants from an external source would be an appropriate and handy approach to cure and alleviate the

after-effects of liver destruction and oxidative imbalance and stress (Li *et al.* 2015).

Carbonic anhydrase 2 (CA2) is present in many tissues but share an important and pivotal task in several types of pathological and physiological mechanisms. In osteoclast cells, bone resorption is controlled by CA2. Renal acidosis and genetic osteoporosis are the main metabolic disorders caused by the deficit of CA2 in humans (Borthwick *et al.*, 2003). TD chickens at their early stage showed higher expressions of CA2 genes (Tian *et al.*, 2009). Similar outcomes have been revealed in our experiment. The reason behind this is the initiation of bone resorption process by the CA2 gene to enhance the cartilage calcification (Tian *et al.*, 2009). Supplementation of GSE remove the TD lesions, recovered the TD chicks and down-regulated the CA2 expression. Former scholars also reported the down-regulation of CA2 expression in rats after the supplementation of GSE (Kim *et al.*, 2018).

**Conclusions:** The current experiment proved that Grape Seed Extract is a natural plant-based extract which owns solid scavenging and bone healing property, and strong antioxidant capacity. GSE provided recovery to chicks affected with TD by dropping TD score, whereas stabilized the width of GP through the down-regulation of the CA2 mRNA expression. Farmers can use this inexpensive drug to recover the commercial broilers suffered from tibial dyschondroplasia.

**Acknowledgments:** The author would like to thank the lab mates and friends who helped in the slaughtering of chickens and buying the chickens and feed and support morally. The study was supported by the National Key Research and Development Program of China (Project No. 2017YFD0502200), and the National Natural Science Foundation of China (31460682).

## REFERENCES

- Ahn SH, Kim HJ, Jeong I, *et al.*, 2011. Grape seed proanthocyanidin extract inhibits glutamate-induced cell death through inhibition of calcium signals and nitric oxide formation in cultured rat hippocampal neurons. *BMC Neurosci* 12:78.
- Borthwick KJ, Kandemir N, Topaloglu R, *et al.*, 2003. A phenocopy of CAII deficiency: a novel genetic explanation for inherited infantile osteopetrosis with distal renal tubular acidosis. *J Med Genet* 40:115-21.
- Demirkaya E, Avci A, Kesik V, *et al.*, 2009. Cardioprotective roles of aged garlic extract, grape seed proanthocyanidin, and hazelnut on doxorubicin-induced cardiotoxicity. *Can J Physiol Pharmacol* 87:633-40.
- Engelbrecht AM, Mattheyse M, Ellis B, *et al.*, 2007. Proanthocyanidin from grape seeds inactivates the PI3-kinase/PKB pathway and induces apoptosis in a colon cancer cell line. *Cancer Lett* 258:144-53.
- Iqbal M, Zhang H, Mehmood K, *et al.*, 2018. Icaritin: a Potential Compound for the Recovery of Tibial Dyschondroplasia Affected Chicken Via Up-Regulating BMP-2 Expression. *Biol Proced Online* 20:15.
- Iqbal MK, Liu J, Nabi F, *et al.*, 2016. Recovery of chicken growth plate by heat-shock protein 90 inhibitors epigallocatechin-3-gallate and apigenin in thiram-induced tibial dyschondroplasia. *Avian Dis* 60:773-8.
- Kim S-H, Bang J, Son C-N, *et al.*, 2018. Grape seed proanthocyanidin extract ameliorates murine autoimmune arthritis through regulation of TLR4/MyD88/NF- $\kappa$ B signaling pathway. *Korean J Intern Med* 33:612.

- Li S, Tan HY, Wang N, et al., 2015. The Role of Oxidative Stress and Antioxidants in Liver Diseases. *Int J Mol Sci* 16:26087-124.
- Long M, Zhang Y, Li Pet et al., 2016. Intervention of Grape Seed Proanthocyanidin Extract on the Subchronic Immune Injury in Mice Induced by Aflatoxin B1. *Int J Mol Sci* 17:516.
- Mehmood K, Zhang H, Iqbal MK, et al., 2018a. Tetramethylpyrazine mitigates toxicity and liver oxidative stress in tibial dyschondroplasia chickens. *Pak Vet J* 38:76-80.
- Mehmood K, Zhang H, Li K, et al., 2018b. Effect of tetramethylpyrazine on tibial dyschondroplasia incidence, tibial angiogenesis, performance and characteristics via HIF-1 $\alpha$ /VEGF signaling pathway in chickens. *Sci Rep* 8:2495.
- Mehmood K, Zhang H, Jiang X, et al., 2019a. Ligustrazine recovers thiram-induced tibial dyschondroplasia in chickens: Involvement of new molecules modulating integrin beta 3. *Ecotoxicol Environ Saf* 168:205-11.
- Mehmood K, Zhang H, Yao W, et al., 2019b. Protective effect of Astragaloside IV to inhibit thiram-induced tibial dyschondroplasia. *Environ Sci Pollut Res Int*. <https://doi.org/10.1007/s11356-019-05032-1>.
- Nabi F, Shahzad M, Liu J, et al., 2016. Hsp90 inhibitor celastrol reinstates growth plate angiogenesis in thiram-induced tibial dyschondroplasia. *Avian Pathol* 45:187-93.
- Perry JJ, Shin DS, Getzoff ED, et al., 2010. The structural biochemistry of the superoxide dismutases. *Biochim Biophys Acta* 1804:245-62.
- Phull AR, Eo SH, Abbas Q, et al., 2016. Applications of Chondrocyte-Based Cartilage Engineering: An Overview. *Biomed Res Int* 2016:1879837.
- Rajput S, Sun L, Zhang N, et al., 2018. Correction: Rajput, S.A. et al. Ameliorative Effects of Grape Seed Proanthocyanidin Extract on Growth Performance, Immune Function, Antioxidant Capacity, Biochemical Constituents, Liver Histopathology and Aflatoxin Residues in Broilers Exposed to Aflatoxin B1. *Toxins* 2017, 9, 371. *Toxins* 10:366.
- Rath NC, Huff WE, Huff GR, 2007. Thiram-induced changes in the expression of genes relating to vascularization and tibial dyschondroplasia. *Poult Sci* 86:2390-5.
- Rekaya R, Sapp RL, Wing T, et al., 2013. Genetic evaluation for growth, body composition, feed efficiency, and leg soundness. *Poult Sci* 92:923-9.
- Ruff CB, Garofalo E, Holmes MA. 2013. Interpreting skeletal growth in the past from a functional and physiological perspective. *Am J Phys Anthropol* 150:29-37.
- Sayin VI, Ibrahim MX, Larsson E, et al., 2014. Antioxidants accelerate lung cancer progression in mice. *Sci Transl Med* 6:221ra215.
- Shahzad M, Liu J, Gao J, et al., 2014b. Hsp-90 inhibitor geldanamycin attenuates liver oxidative stress and toxicity in thiram-induced tibial dyschondroplasia. *Pak Vet J* 34:545-7.
- Shahzad M, Liu J, Gao J, et al., 2015. Differential expression of extracellular matrix metalloproteinase inducer (EMMPRIN/CD147) in avian tibial dyschondroplasia. *Avian Pathol* 44:13-8.
- Sharma SD, Katiyar SK, 2010. Dietary grape seed proanthocyanidins inhibit UVB-induced cyclooxygenase-2 expression and other inflammatory mediators in UVB-exposed skin and skin tumors of SKH-1 hairless mice. *Pharm Res* 27:1092-102.
- Tian W-x, Li J-k, Qin P, et al., 2013. Screening of differentially expressed genes in the growth plate of broiler chickens with tibial dyschondroplasia by microarray analysis. *BMC genomics* 14:276.
- Tian W, Zhang W, Li J, et al., 2009. Identification of differentially expressed genes in the growth plate of broiler chickens with thiram-induced tibial dyschondroplasia. *Avian Pathol* 38:161-6.
- Wen W, Lu J, Zhang K, et al., 2008. Grape seed extract inhibits angiogenesis via suppression of the vascular endothelial growth factor receptor signaling pathway. *Cancer Prev Res* 1:554-61.
- Xu ZC, Yin J, Zhou B, et al., 2015. Grape seed proanthocyanidin protects liver against ischemia/reperfusion injury by attenuating endoplasmic reticulum stress. *World J Gastroenterol* 21:7468-77.
- Zhang H, Mehmood K, Jiang X, et al., 2019. Identification of differentially expressed MiRNAs profile in a thiram-induced tibial dyschondroplasia. *Ecotoxicol Environ Saf* 175:83-9.
- Zhang H, Mehmood K, Jiang X, et al., 2018. Effect of tetramethyl thiuram disulfide (thiram) in relation to tibial dyschondroplasia in chickens. *Environ Sci Pollut Res Int* 25:28264-74.
- Zhen J, Qu Z, Fang H, et al., 2014. Effects of grape seed proanthocyanidin extract on pentylenetetrazole-induced kindling and associated cognitive impairment in rats. *Int J Mol Med* 34:391-8.